



Efficacy of rituximab in thymoma associated minimal change disease: case report

Zhour El Ouafi, Clovis Mugnier, Robin Jeannet, Clément Danthu, Marion Duval, Valère Belle Mbou, Fatouma Touré

► To cite this version:

Zhour El Ouafi, Clovis Mugnier, Robin Jeannet, Clément Danthu, Marion Duval, et al.. Efficacy of rituximab in thymoma associated minimal change disease: case report. BMC Nephrology, 2021, 22 (1), pp.303. 10.1186/s12882-021-02479-8 . inserm-03356618

HAL Id: inserm-03356618

<https://inserm.hal.science/inserm-03356618>

Submitted on 28 Sep 2021

HAL is a multi-disciplinary open access archive for the deposit and dissemination of scientific research documents, whether they are published or not. The documents may come from teaching and research institutions in France or abroad, or from public or private research centers.

L'archive ouverte pluridisciplinaire **HAL**, est destinée au dépôt et à la diffusion de documents scientifiques de niveau recherche, publiés ou non, émanant des établissements d'enseignement et de recherche français ou étrangers, des laboratoires publics ou privés.

CASE REPORT

Open Access

Efficacy of rituximab in thymoma associated minimal change disease: case report



Zhour El Ouafi^{1†}, Clovis Mugnier^{1†}, Robin Jeannet^{2,3}, Clément Danthu¹, Marion Duval¹, Valère Belle Mbou⁴ and Fatouma Touré^{1,3*}

Abstract

Background: Thymomas have been associated with a broad spectrum of autoimmune diseases. Minimal change disease (MCD) is the most frequent pathological lesion reported. Pathophysiological mechanisms involved in secondary MCD, and linking MCD to thymoma are not yet fully explained, although the hypothesis of T cell dysfunction has been suggested. The fundamental therapeutic principles are steroids and surgical treatment of thymoma, but failures and relapses often require immunosuppressant combinations.

Case presentation: A 62-year-old female was admitted in our unit for a nephrotic syndrome associated with a thymoma. The diagnosis of thymoma associated MCD was confirmed by kidney biopsy. After surgical resection of the thymoma and steroid therapy, no remission was observed. Immunosuppressive therapy was then intensified with introduction of rituximab. Here, we report a steroid-resistant nephrotic syndrome secondary to MCD associated thymoma, which achieved complete remission after rituximab therapy. To the best of our knowledge, this is the first report of the use and efficacy of rituximab therapy in this pathology.

Conclusions: Our case report suggests that primary and secondary MCD may share similar pathophysiological mechanisms. It does not allow us to draw any conclusions about the mechanism of action of rituximab, but we believe this report argues for the safety and efficacy of rituximab use in thymoma-associated MCD, and therefore constitutes a rationale for future studies.

Keywords: Glomerulonephritis, Minimal change disease, Thymoma, Rituximab

Background

Thymomas have been associated with a broad spectrum of autoimmune diseases. Renal involvement has also been described in patients with thymic tumors, but this association is rare. Minimal change disease (MCD) is the most frequent pathological lesion reported. The pathophysiological mechanisms involved in primary idiopathic MCD or secondary MCD, and linking MCD to thymoma,

are not yet fully explained, although the hypothesis of T cell dysfunction has been suggested. The fundamental therapeutic principles are steroids and surgical treatment of thymoma, but failures and relapses often require immunosuppressant combinations. Here, we report a case of steroid-resistant nephrotic syndrome secondary to MCD associated thymoma, which achieved complete remission after rituximab therapy.

* Correspondence: fatouma.toure@chu-limoges.fr

[†]Zhour El Ouafi and Clovis Mugnier contributed equally to this work.

¹CHU Limoges, Division of Nephrology, Limoges, France

³CNRS 7276 - Inserm U1262, CRIBL, University of Limoges, Limoges, France

Full list of author information is available at the end of the article



© The Author(s). 2021 **Open Access** This article is licensed under a Creative Commons Attribution 4.0 International License, which permits use, sharing, adaptation, distribution and reproduction in any medium or format, as long as you give appropriate credit to the original author(s) and the source, provide a link to the Creative Commons licence, and indicate if changes were made. The images or other third party material in this article are included in the article's Creative Commons licence, unless indicated otherwise in a credit line to the material. If material is not included in the article's Creative Commons licence and your intended use is not permitted by statutory regulation or exceeds the permitted use, you will need to obtain permission directly from the copyright holder. To view a copy of this licence, visit <http://creativecommons.org/licenses/by/4.0/>. The Creative Commons Public Domain Dedication waiver (<http://creativecommons.org/publicdomain/zero/1.0/>) applies to the data made available in this article, unless otherwise stated in a credit line to the data.

Case presentation

A 62-year-old female was admitted for dyspnea. Her only medical history was cutaneous lupus treated with

hydroxychloroquine sulfate for 8 years. Physical examination found dyspnea, edema limited to the lower extremities and superior vena cava syndrome. Laboratory tests confirmed hypoxemia with PaO₂ at 70 mmHg; and normal renal function (creatinine: 0.97 mg/dL). A computed tomography (CT) scan found normal pulmonary parenchyma and vascularization, but revealed the presence of an anterior mediastinal mass. A PET scan confirmed positive metabolic activity of the mediastinal mass (Fig. 1A). A biopsy was performed under mediastinoscopy. Pathological examination of the mass revealed the presence of pseudo-epithelial tumor cells of the thymus, while the thymic cortex was normal, without lymphocyte infiltration in the tumor tissue. These features led to a diagnosis of type A non-invasive thymoma (Fig. 1B).

While investigations on the mediastinal mass were being performed, the patient developed acute kidney injury (Creatinine 4.7 mg/dL), with nephrotic syndrome: serum

albumin was 9.7 g/L, proteinuria was 17 g/g (composed of more than 80% of albumin) and microscopic hematuria was positive. In agreement with the nephrotic syndrome, a high level of cholesterol (total cholesterol = 3.07 g/l triglycerides = 1.19 g/l, LDL = 2.13 g/l), and lower levels of serum immunoglobulins (IgG 2.58 g/l, IgA 1.73 g/l, IgM 2.5 g/l) were also found. Results of the renal biopsy were as follows: normal kidney parenchyma on optical microscopy and immuno-fluorescence analysis without any proliferation or deposition. Electronic microscopy showed extensive foot process effacement corresponding to a loss of cell differentiation, loss of pedicels and increased collagen matrix production, creating a gap between the podocyte and glomerular basement membrane (Fig. 1D). No podocyte detachment was observed and there was no evidence in favour of a diagnosis of focal segmental glomerulosclerosis. Regarding immunologic tests, anti-nucleic antibodies were positive

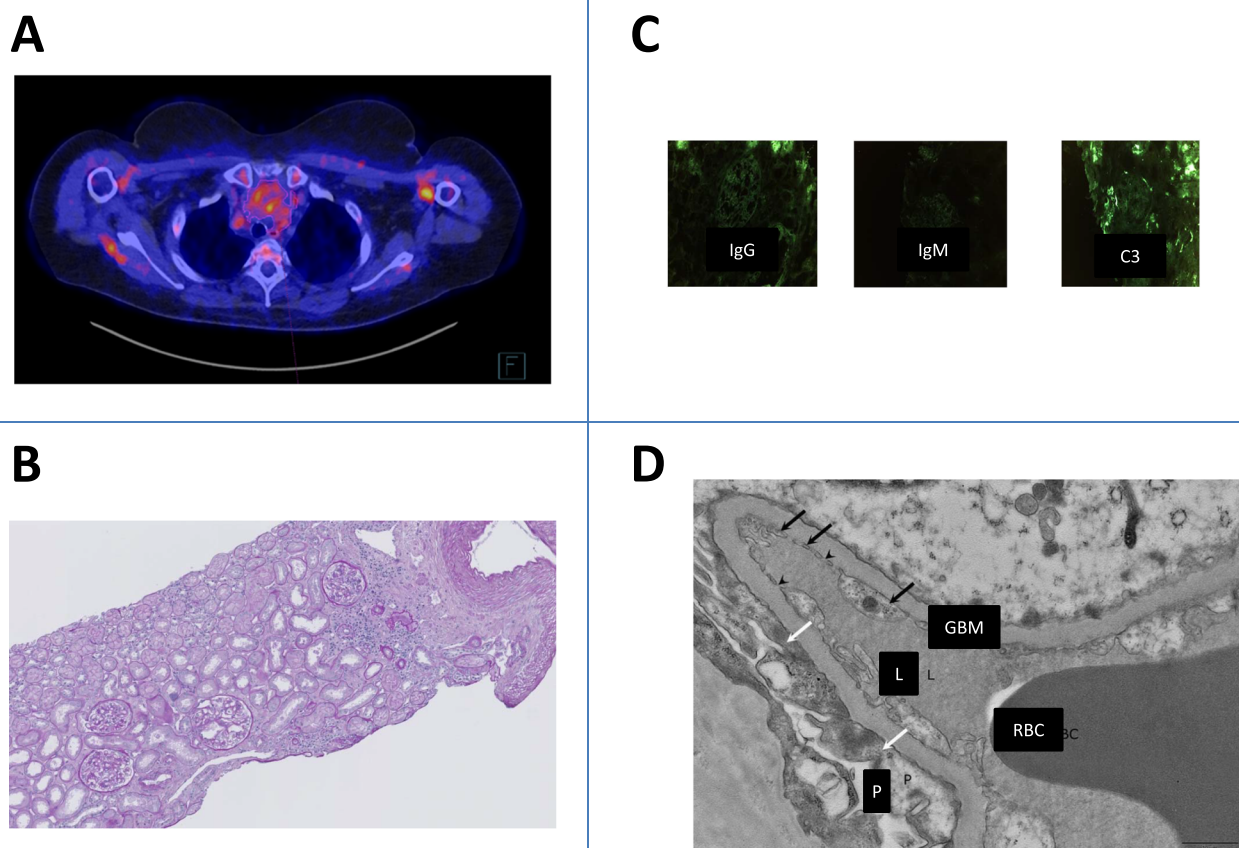

Fig. 1 Images of the thymoma and renal histology. **A** Transaxial Fluorine-18 Fluorodeoxyglucose positron emission tomography - computed tomography (F-18-FDG PET/CT) images show a nodular thymic mass in the anterior mediastinum with moderate uptake (maximum standardized uptake value = 4). **B** Light microscopy analysis (periodic acid-Schiff stain, $\times 100$): the glomeruli show no proliferation, no sclerosis, no inflammation or necrosis and the Bowman space is unremarkable. **C** Immunofluorescence microscopy found no deposits (IgM, IgG, C3). **D** Ultrastructural analysis: transmission electron micrograph (JEOL JEM 1400 Flash) of peripheral capillary loops demonstrating extensive foot process effacement, with no immune complexes, normal mesangial cellularity and matrix, and normal thickness of the glomerular basement membrane. There is no evidence of podocyte detachment consistent with a diagnosis of FSGS. Black arrow: endothelial cell. Arrowhead: fenestrae. White arrow: diffuse effacement of podocyte foot processes. (GBM: glomerular basement membrane. L: lumen of glomerular capillary. P: podocyte. RBC: red blood cell)

(1/160), but Extractable Nuclear Antigen (ENA) antibodies, complement fractions C3/C4, and anti-neutrophil cytoplasmic antibodies were negative. Similarly, tests for HIV, hepatitis B and C, and cryoprotein were all negative. Our final diagnosis was minimal change disease (MCD) associated with thymoma. Therefore, oral prednisolone (1 mg/kg/day) was initiated immediately and thymectomy was performed.

Eight weeks after initiation of the steroid therapy, the patient showed a significant lack of response to steroid therapy, with serum albumin of 10 g/L, and proteinuria of 13.5 g/g. Clinical examination found exacerbation of asthenia as well as edema. Given the intensity and the persistence of nephrotic syndrome, with no improvement after steroid induction, we decided to reinforce the treatment with rituximab (1 g given twice, 15 days apart). We monitored the CD19 count (96/mm³ before administration and 0/mm³ after the second dose - this is in agreement with the profound lymphocyte depletion expected). Over the following days, we noticed a progressive improvement in both

albuminemia and proteinuria. Complete remission was observed 3 weeks after infusion of rituximab. We followed French guidelines for tapering off the corticosteroids. After 11 weeks at high dose (1 mg/kg/day = 80 mg/d from 09/06/19 to 22/08/19), we pursued with 50 mg/d for 2 weeks, 35 mg/d for 2 weeks, 25 mg/d for 2 weeks, 20 mg/d for 2 weeks, 17.5 mg/d for 2 weeks, 15 mg/d for 2 weeks, 10 mg/d for 2 weeks, 7.5 mg/d for 4 weeks, 5 mg/d for 4 weeks, followed by steroid withdrawal using hydrocortisone. At the last follow-up, serum albumin was 38 g/L, proteinuria was 0.6 g/g and creatinine 0.83 mg/dL (Fig. 2A). The patient consented to collection of serum at different timepoints. We performed a cytokine profile using a bead assay (Legendplex human inflammation panel, Biolegend, San Diego, CA) on serum collected before (BM1, BM2 and BM3) and after treatment with rituximab (BM4). We did not find any deregulation of the cytokine profile before treatment with rituximab, either on the TH1 side (INF γ , TNF, IL6, IL12) or the TH2 side (IL4, IL5, IL10, IL13). Cytokines were in the normal range, except for MCP1 and IL18, which were increased.

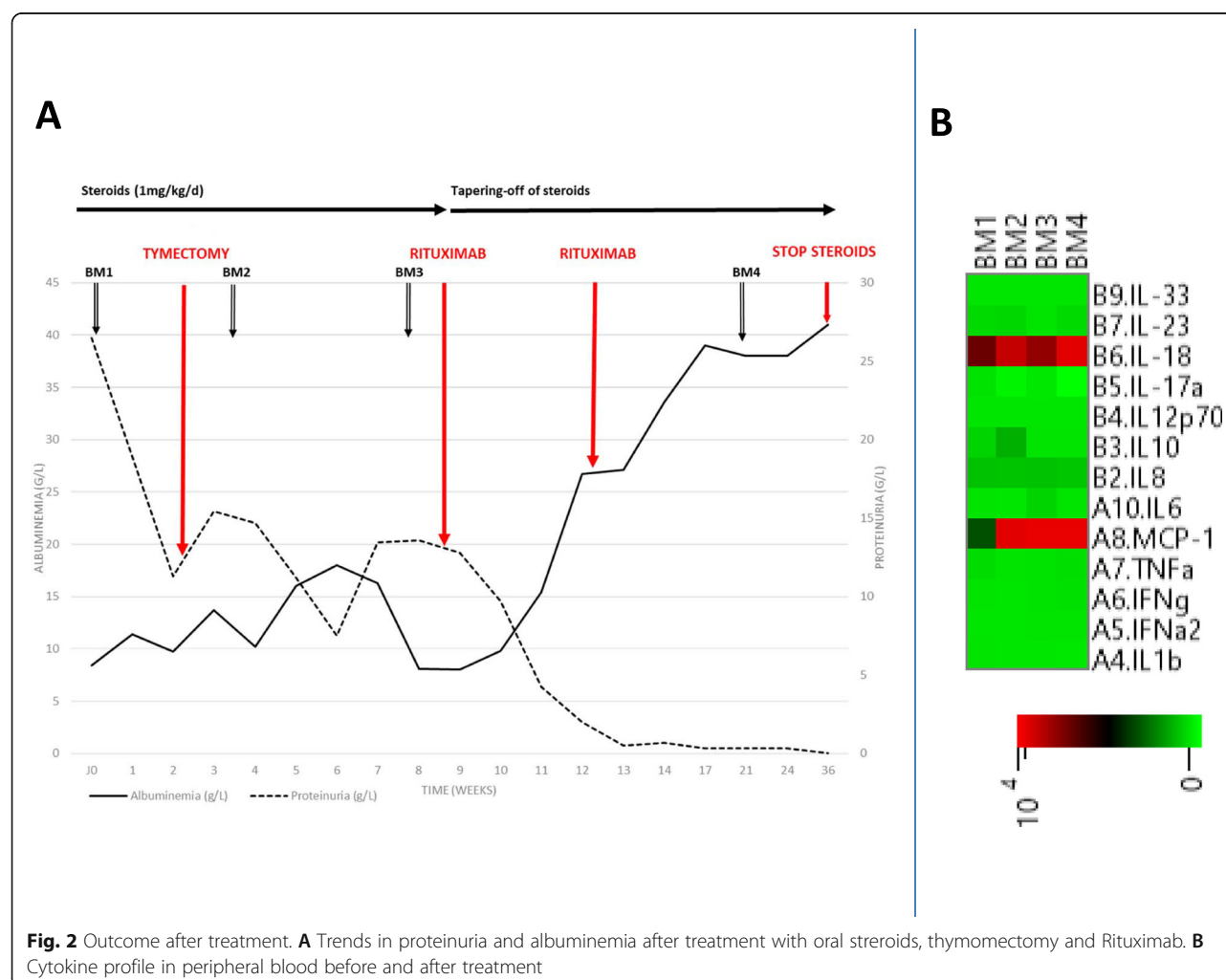

Fig. 2 Outcome after treatment. **A** Trends in proteinuria and albuminemia after treatment with oral steroids, thymectomy and Rituximab. **B** Cytokine profile in peripheral blood before and after treatment

Interestingly, no modification was found on the serum collected after treatment with rituximab, suggesting that the beneficial effect of this treatment was not mediated by a modification of the cytokine balance (Fig. 2B and C).

Discussion and conclusion

To the best of our knowledge, the present case is the first to report the efficacy of rituximab in thymoma-associated MCD. This syndrome is considered to be sensitive to surgical removal of the thymoma and to steroid therapy, but we observed only a partial effect with this strategy in the present case. Reinforcement of the treatment with rituximab appeared to be beneficial and safe.

The thymus is a primary lymphoid organ that plays a significant role in the development and maintenance of cell-mediated immunity and central tolerance. The thymus is involved in the control of T lymphocyte maturation, positive and negative selection, and suppression of autoreactive T lymphocytes. Because the thymus is essential for the suppression of the immune response against autoantigens, it is not surprising to find that thymic tumors are associated with defects in thymic functions and with immunological disorders. Indeed, thymomas have been associated with a broad spectrum of autoimmune disorders, such as myasthenia gravis, pure red-cell aplasia, systemic lupus erythematosus and pemphigus vulgaris [1]. Renal involvement has been also reported, such as MCD, focal segmental glomerulosclerosis, membranous nephropathy and ANCA-associated glomerulonephritis [2]. Thymoma-associated glomerulonephritis is rare, as occurrence of nephropathy is rarely reported in most retrospective surgical series (< 1%). The most frequently described type of glomerular involvement is MCD [2], and it is thus considered as secondary MCD, as opposed to primary idiopathic MCD. There is no recommendation for treatment. However, the fundamental therapy is based on steroid therapy and thymectomy. The sensitivity of thymoma-associated MCD to steroids is usually about 84% [2]. Second line treatment is sometimes necessary and includes cyclosporine, cyclophosphamide, azathioprine, or chlorambucil, but severe adverse effects are possible and should be considered [2]. Recently, rituximab has been used for the treatment of primary MCD with good results and few adverse effects [3]. While rituximab has been successfully used in other autoimmune manifestations of thymoma [4], we did not find any report of its use in MCD associated with thymoma. We decided to treat this patient with rituximab instead of more conventional therapies (calcineurin inhibitors, cyclophosphamide) for several reasons. Firstly, to preserve kidney function and avoid nephrotoxicity related to some therapies. Secondly, because of the demonstrated efficacy of rituximab for idiopathic nephrotic syndrome caused by

MCD [5] and finally for a strategy of “steroid saving” [6]. Here, we report the efficacy of rituximab in this pathology. In the present case, clinical symptoms disappeared within a few days, and remission was obtained within 3 weeks after administration of rituximab, without any adverse event.

The pathophysiological mechanisms involved in primary idiopathic and secondary MCD are not clearly identified. In primary idiopathic MCD, in addition to mechanisms disrupting the integrity of the cytoskeleton at the podocyte level, altered activation of T lymphocytes has also been suggested as a key factor [7]. Indeed T lymphocyte deregulation has been reported in vivo in patients and in animal models of MCD, with a lack of differentiation of T lymphocytes, a reduced number of T regulatory lymphocytes, increased secretion of both Th1 and Th2 cytokines and dysregulation of the cooperation between B and T lymphocytes [8, 9]. These abnormalities are also characteristic features of thymoma, thus suggesting that T-mediated immunologic disorders are important factors in the pathogenesis of MCD [10].

The efficacy of rituximab as a B-depleting agent in T cell-mediated affections such as MCD raises many questions about the mechanisms of action involved. Rituximab is known to have both direct and indirect effects. First, it is established that B lymphocytes are involved in modulation of T lymphocyte functions, such as activation, production of cytokines and growth factor synthesis. Therefore, depletion of B cells with rituximab will have an indirect effect on T cells by the disruption of T and B cooperation [11]. In addition, rituximab can act directly on the podocyte to maintain the cytoskeleton, after fixation on sphingomyelin phosphodiesterase acid-like 3B (SMPD L3B) [11]. In the case reported here, we did not find any modification of the cytokine environment, suggesting that the beneficial effect of rituximab may not rely on the modulation of lymphocyte activation.

In this present case, we report a beneficial effect of rituximab administration in thymoma-associated MCD. This case report does not allow us to draw any conclusions about the mechanism of action of rituximab, but we believe these findings argue for the safety and efficacy of rituximab use in thymoma-associated MCD, and therefore constitute a strong rationale for future studies.

Abbreviations

MCD: Minimal Change Disease; CT: Computed Tomography; SMPD L3B: Sphingomyelin phosphodiesterase acid-like 3B

Acknowledgements

The authors would like to thank Ms. Florence Glaudet-Laforet for excellent technical assistance.

Authors' contributions

CD, MD, CM, ZEO and FT were involved in the clinical management of the patient. CM, ZEO, FT collected the data and wrote the first version of the manuscript. RJ conducted the cytokine analysis. VMB realized the renal histologic study. ZEO, CM, CD, MD, RJ, VMB and FT approved the final version of the manuscript. The author(s) read and approved the final manuscript.

Funding

No funding was obtained for this study.

Availability of data and materials

Not applicable.

Declarations**Ethics approval and consent to participate**

Approval was obtained from the Institutional Review Board of hospital University of Limoges.

Consent for publication

Written informed consent was obtained from the patient for publication of this case report and any accompanying images. A copy of the written consent is available for review by the Editor of this journal.

Competing interests

The authors have no conflict of interest to disclose.

Author details

¹CHU Limoges, Division of Nephrology, Limoges, France. ²CHU Limoges, Division of Immunology, Limoges, France. ³CNRS 7276 - Inserm U1262, CRIBL, University of Limoges, Limoges, France. ⁴CHU Limoges, Division of Anatomopathology, Limoges, France.

Received: 19 March 2021 Accepted: 21 July 2021

Published online: 07 September 2021

References

1. Thomas CR, Wright CD, Loehrer PJ. Thymoma: state of the art. *J Clin Oncol*. 1999;17(7):2280–9. <https://doi.org/10.1200/JCO.1999.17.7.2280>.
2. Karras A, de Montpreville V, Fakhouri F, Grünfeld JP, Lesavre P. Renal and thymic pathology in thymoma-associated nephropathy: report of 21 cases and review of the literature. *Nephrol Dial Transplant*. 2005;20(6):1075–82. <https://doi.org/10.1093/ndt/gfh615>.
3. Iijima K, Sako M, Nozu K, Mori R, Tsuchida N, Kamei K, et al. Rituximab for childhood-onset, complicated, frequently relapsing nephrotic syndrome or steroid-dependent nephrotic syndrome: a multicentre, double-blind, randomised, placebo-controlled trial. *Lancet (London, England)*. 2014;384:1273–81.
4. Sveinsson O, Piehl F, Aspegren O, Hietala MA. Successful combined treatment with thymectomy, rituximab and tocilizumab for severe thymoma-associated multi autoimmune syndrome. *J Neuroimmunol*. 2019;336:577028. <https://doi.org/10.1016/j.jneuroim.2019.577028>.
5. Munyentwali H, Bouachi K, Audard V, Remy P, Lang P, Mojaat R, et al. Rituximab is an efficient and safe treatment in adults with steroid-dependent minimal change disease. *Kidney Int*. 2013;83(3):511–6. <https://doi.org/10.1038/ki.2012.444>.
6. Ruggenti P, Ruggiero B, Cravedi P, Vivarelli M, Massella L, Marasà M, et al. Rituximab in steroid-dependent or frequently relapsing idiopathic nephrotic syndrome. *J Am Soc Nephrol*. 2014;25(4):850–63. <https://doi.org/10.1681/ASN.2013030251>.
7. Shalhoub RJ. Pathogenesis of lipid nephrosis: a disorder of T-cell function. *Lancet (London, England)*. 1974;2:556–60.
8. Le Berre L, Bruneau S, Naulet J, Renaudin K, Buzelin F, Usal C, et al. Induction of T regulatory cells attenuates idiopathic nephrotic syndrome. *J Am Soc Nephrol*. 2009;20(1):57–67. <https://doi.org/10.1681/ASN.2007111244>.
9. Liu LL, Qin Y, Cai JF, Wang HY, Tao JL, Li H, et al. Th17/Treg imbalance in adult patients with minimal change nephrotic syndrome. *Clinical immunology (Orlando, Fla)*. 2011;139:314–20.
10. Gharwan H, Tomita Y, Lee MJ, Thomas A, Berman A, Giaccone G, et al. Alterations of immune cell subsets in relapsed, thymoma-associated minimal change disease: a case report. *Oncol Lett*. 2015;10(2):1155–8. <https://doi.org/10.3892/ol.2015.3325>.
11. Ravani P, Bonanni A, Rossi R, Caridi G, Ghiggeri GM. Anti-CD20 antibodies for idiopathic nephrotic syndrome in children. *Clin J Am Soc Nephrol*. 2016;11(4):710–20. <https://doi.org/10.2215/CJN.08500815>.

Publisher's Note

Springer Nature remains neutral with regard to jurisdictional claims in published maps and institutional affiliations.

Ready to submit your research? Choose BMC and benefit from:

- fast, convenient online submission
- thorough peer review by experienced researchers in your field
- rapid publication on acceptance
- support for research data, including large and complex data types
- gold Open Access which fosters wider collaboration and increased citations
- maximum visibility for your research: over 100M website views per year

At BMC, research is always in progress.

Learn more biomedcentral.com/submissions

