



## Lemierre's syndrome and genetic polymorphisms: a case report.

Jean-Michel Constantin, Jean-Paul Mira, Renaud Guerin, Sophie Cayot-Constantin, Olivier Lesens, Florence Gourdon, Jean-Pierre Romaszko, Philippe Linval, Henri Laurichesse, Jean-Etienne Bazin

### ► To cite this version:

Jean-Michel Constantin, Jean-Paul Mira, Renaud Guerin, Sophie Cayot-Constantin, Olivier Lesens, et al.. Lemierre's syndrome and genetic polymorphisms: a case report.. BMC Infectious Diseases, 2006, 6, pp.115. 10.1186/1471-2334-6-115 . inserm-00089438

**HAL Id: inserm-00089438**

**<https://www.hal.inserm.fr/inserm-00089438>**

Submitted on 18 Aug 2006

**HAL** is a multi-disciplinary open access archive for the deposit and dissemination of scientific research documents, whether they are published or not. The documents may come from teaching and research institutions in France or abroad, or from public or private research centers.

L'archive ouverte pluridisciplinaire **HAL**, est destinée au dépôt et à la diffusion de documents scientifiques de niveau recherche, publiés ou non, émanant des établissements d'enseignement et de recherche français ou étrangers, des laboratoires publics ou privés.

## Case report

## Open Access

### Lemierre's syndrome and genetic polymorphisms: a case report

Jean-Michel Constantin<sup>\*1</sup>, Jean-Paul Mira<sup>2</sup>, Renaud Guerin<sup>1</sup>, Sophie Cayot-Constantin<sup>1</sup>, Olivier Lesens<sup>3</sup>, Florence Gourdon<sup>3</sup>, Jean-Pierre Romaszko<sup>4</sup>, Philippe Linval<sup>5</sup>, Henri Laurichesse<sup>3</sup> and Jean-Etienne Bazin<sup>1</sup>

Address: <sup>1</sup>Adult Intensive Care Unit, Department of anesthesiology and intensive care, University Hospital of Clermont-Ferrand, Hotel-Dieu Hospital, F-63058 Clermont-Ferrand, France, <sup>2</sup>Medical Intensive Care Unit and Cochin Institute INSERM U567, Cochin Saint-Vincent de Paul University Hospital, Paris, France, <sup>3</sup>Infectious Diseases and Tropical Medicine Department, University Hospital of Clermont-Ferrand, Hotel-Dieu Hospital, F-63058 Clermont-Ferrand, France, <sup>4</sup>Laboratory of Bacteriology, University Hospital of Clermont-Ferrand, F-63000 Clermont-Ferrand, France and <sup>5</sup>Intensive Care Unit, Moulins-Yzeure Hospital, Moulins, France

Email: Jean-Michel Constantin<sup>\*</sup> - [jmconstantin@chu-clermontferrand.fr](mailto:jmconstantin@chu-clermontferrand.fr); Jean-Paul Mira - [jean-paul.mira@cch.ap-hop-paris.fr](mailto:jean-paul.mira@cch.ap-hop-paris.fr); Renaud Guerin - [rguerin@chu-clermontferrand.fr](mailto:rguerin@chu-clermontferrand.fr); Sophie Cayot-Constantin - [scayot@chu-clermontferrand.fr](mailto:scayot@chu-clermontferrand.fr); Olivier Lesens - [olesens@chu-clermontferrand.fr](mailto:olesens@chu-clermontferrand.fr); Florence Gourdon - [fgourdon@chu-clermontferrand.fr](mailto:fgourdon@chu-clermontferrand.fr); Jean-Pierre Romaszko - [jpromaszko@chu-clermontferrand.fr](mailto:jpromaszko@chu-clermontferrand.fr); Philippe Linval - [philippe.linval@wanadoo.fr](mailto:philippe.linval@wanadoo.fr); Henri Laurichesse - [hlaurichesse@chu-clermontferrand.fr](mailto:hlaurichesse@chu-clermontferrand.fr); Jean-Etienne Bazin - [jebazin@chu-clermontferrand.fr](mailto:jebazin@chu-clermontferrand.fr)

<sup>\*</sup> Corresponding author

Published: 17 July 2006

Received: 28 February 2006

BMC Infectious Diseases 2006, 6:115 doi:10.1186/1471-2334-6-115

Accepted: 17 July 2006

This article is available from: <http://www.biomedcentral.com/1471-2334/6/115>

© 2006 Constantin et al; licensee BioMed Central Ltd.

This is an Open Access article distributed under the terms of the Creative Commons Attribution License (<http://creativecommons.org/licenses/by/2.0>), which permits unrestricted use, distribution, and reproduction in any medium, provided the original work is properly cited.

## Abstract

**Background:** Lemierre's syndrome presents a classic clinical picture, the pathophysiology of which remains obscure. Attempts have been made to trace genetic predispositions that modify the host detection of pathogen or the resultant systemic reaction.

**Case presentation:** A 17-year old female, with no previous medical history, was admitted to the intensive care unit for septic shock, acute respiratory distress syndrome and Lemierre's syndrome. Her DNA was assayed for single nucleotide polymorphisms previously incriminated in the detection of the pathogen, the inflammatory response and the coagulation cascade. We observed functional variations in her Toll like 5 receptor (TLR 5) gene and two coagulation variations (Tissue Factor (TF) 603 and Plasminogen-Activator-Inhibitor-I (PAI-I) 4G-4G homozygosity) associated with thrombotic events.

**Conclusion:** The innate immune response and the prothrombogenic mutations could explain, at least in part, the symptoms of Lemierre's syndrome. Genomic study of several patients with Lemierre's syndrome may reveal its pathophysiology.

## Background

Lemierre's syndrome presents a classic [1] but exceptional clinical picture (0.8 per million people per year) [2], the physiopathology of which remains obscure. Over the last few years, there has been a noticeable increase in efforts to identify genetic predispositions that modify the detection of the pathogen by the host or the resultant systemic reac-

tion, efforts that may enhance our understanding of this syndrome. This article describes a young woman with Lemierre's syndrome who was found to carry several genetic polymorphisms: a single nucleotide polymorphism (SNP) in the TLR 5, and SNPs on the gene promoters coding for TF and PAI-1.



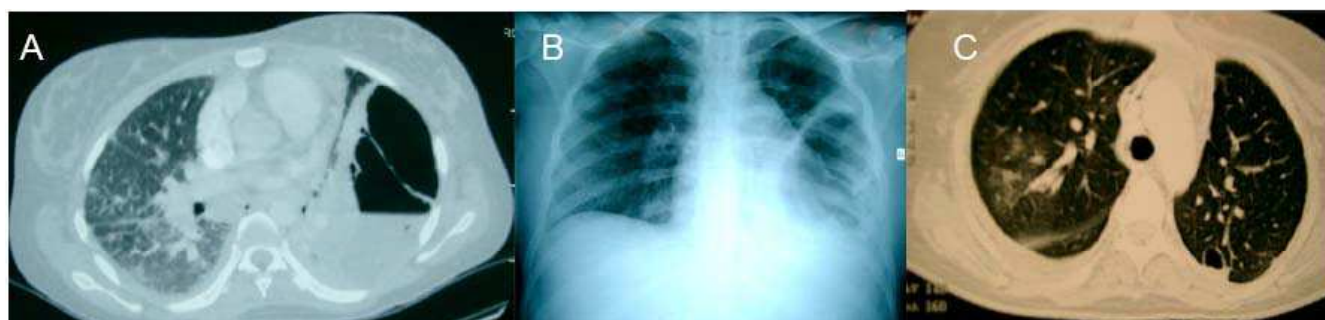

**Figure 1**  
Initial thoracic CT-scan (A) and chest X-ray (B), thoracic CT-scan after chest tube and under mechanical ventilation (C).

### Case presentation

A 17-year old female with no previous medical history was admitted to the emergency room of a general hospital due to a deterioration of her general condition, with fever, dyspnea and a paroxysmal severe cough. Two weeks previously, she had presented with an acute pharyngitis, which was treated with amoxicillin for 8 days. At admission, she presented with persistent lateral cervical pain, hyperleukocytosis (leukocyte count of  $13,300/\text{m}^3$ , including 90% neutrophils) and a CRP at 450 mg/L, combined with an X-ray shadow on the bottom left lung. This led to a diagnosis of community acquired pneumonia. Blood samples were collected for culture and the patient benefited from treatment with amoxicillin/clavulanic acid and erythromycin.

After 48 hours in hospital, the blood cultures were positive for anaerobic Gram negative bacilli. Her antibiotic therapy was modified, to a combination of cefotaxime, gentamicin and metronidazole. Following the appearance of pain in the two hypochondria, a thoraco-abdominal CT scan was performed, which revealed a voluminous build-up of air and fluid in the left thorax (Fig 1A) and a heterogeneous hepato-splenomegaly. Within a few hours, the patient presented with a body temperature of  $39^{\circ}7$ , respiratory failure with hypotension and awareness disorders, requiring the use of mechanical ventilation and vascular filling with crystalloids followed by the administration of norepinephrine ( $1 \mu\text{g}/\text{kg}/\text{min}$ ). She was diagnosed with Lemierre's syndrome and transferred to the intensive care unit of a university hospital center.

At admission to the intensive care unit, the patient presented with severe ARDS, with a  $\text{PaO}_2/\text{FiO}_2$  ratio at 65 mmHg, PEEP14, bilateral alveolo-interstitial syndrome, left pyopneumothorax on chest x-ray (Fig 1B) and septic shock. Biologically, her CRP was 475 mg/L and her procalcitonine was 92 mg/L. A left thoracic drain was installed, which removed 350 ml of the purulent liquid. Mechanical ventilation was implemented according to the recommen-

dations of the National Institutes of Health. Her antibiotic regimen was modified to a combination of imipenem/cilastatin (3000 mg/day) and metronidazole (1500 mg/day). An ACTH test was performed, which showed 840 nmol/Lat baseline and 895 nmol/L 1 hour after injection, and she was started on treatment with 300 mg/day hydrocortisone.

Four days later, a second set of thoracic, cerebral and abdominal CT scans was performed. In addition to the abscess of the lingula and the drained pyopneumothorax, these scans revealed a large number of small abscesses of the upper and median lobes of the right lung (Fig 1C), a stable appearance of the hepato-splenomegaly and a partial thrombosis of the left internal jugular vein, without any appearance of stroke.

The anaerobic Gram negative bacillus was identified as a *Fusobacterium necrophorum* sensitive to penicillin, and she was treated with penicillin G for 15 days. The patient improved, becoming afebrile and with normal blood pressure. Withdrawal of ventilation was started and the patient was weaned from the respiratory assistance after 3 days. She was discharged from the intensive care unit 12 days after admission.

Her DNA was assayed for SNPs previously incriminated in the detection of the pathogen, the inflammatory response and the coagulation cascade (Table 1). We observed functional variations in her TLR 5 gene and two coagulation variations (heterozygous TF603 and PAI-1 4G-4G homozygosity) associated with thrombotic events.

### Discussion

Lemierre's syndrome is frequently due to infection with a strictly anaerobic Gram negative bacillus, *Fusobacterium necrophorum*, a saprophyte of the oropharynx, digestive tract and genital pathways. Lemierre's syndrome, which mainly affects young patients without any previous medical history, consists of a combination of fever, shivering,

**Table 1: Genotype findings at all loci tested. Functional variations were observed in the TLR 5 gene, the flagellin receptor, TLR5-F616L, a heterozygous mutation TLR5-R392 and two coagulation variations resulting in thrombotic events (HT TF603 and PAI-1 4G-4G homozygous). Genes encoding proteins involved in inflammation genes were normal.**

|            | Ref       | WT/WT | WT/M | M/M |            | WT/WT     | WT/M | M/M |
|------------|-----------|-------|------|-----|------------|-----------|------|-----|
| TLR2 R753Q | rs5743708 | X     |      |     | IL 10-1082 | rs1800872 | X    |     |
| TLR5-R392  | rs5744168 |       | X    |     | TNF b1/b2  | rs2229094 | X    |     |
| TLR5-N592S | rs2072494 | X     |      |     | TNF 238    | rs361525  | X    |     |
| TLR5-F616L | rs5744174 |       |      | X   | TNF 308    | rs1800629 | X    |     |
| TLR4 D299G | rs4986790 | X     |      |     | TNF 376    | rs1800750 | X    |     |
| Fc-GrIIα   | rs1801274 | X     |      |     | PAI-1      | rs1799768 |      | X   |
| CD 14      | rs2569190 |       | X    |     | Fibrinogen | rs6050    | X    |     |
| SPD 11     | rs721917  | X     |      |     | TF p603    | [14]      |      | X   |
| SPD 160    | rs2243639 |       | X    |     | EPCR       | rs867186  | X    |     |
| MIF        | rs755622  |       | X    |     | Factor II  | rs1799963 | X    |     |
| IL 6       | rs1800795 |       | X    |     | Factor V   | Rs6025    | X    |     |
| IL 10-592  | rs1800872 |       | X    |     | Factor VII | Rs6046    | X    |     |

Abbreviations : Toll like receptor (TLR); Fc receptor for IgG (Fc-gamma RII); macrophage migration inhibitory factor (MIF); Endothelial protein C receptor (EPCR); Tissue factor (TF); Tumor Necrosis Factor (TNF); Surfactant Protein D (SPD); WT: Wild type concerns the frequent allele; M: mutation concerns the rare allele. Ref: reference number for the studied SNP.

deterioration of the general condition, and pain and/or cervical tumefaction along the sterno-cleido-mastoid muscle, resulting from a suppurative thrombophlebitis of the tonsillar and peri-tonsillar veins that can extend to the internal jugular vein. This rare syndrome usually occurs following a banal pharyngitis. The appearance of pulmonary symptomatology (cough, dyspnea, thoracic pain) and/or abdominal symptomatology (hepato and/or spleno-megaly, hepatalgia, cholestasis and/or biological cytolysis) suggesting septic metastases, points to Lemierre's syndrome and justifies the implementation of a suitable antibiotic regimen. Other septic phenomena, such as arthritis, mediastinitis, meningitis and/or endocarditis, are found more rarely.

The physiopathology of Lemierre's syndrome remains controversial. *Fusobacterium necrophorum* [3] is a commensal of the normal flora of the human oropharynx, digestive tract, genital and urinary pathways and normally does not invade those mucosae. It is not known why *Fusobacterium necrophorum* becomes pathogenic in certain individuals, although a lowering of local pharyngeal defenses following a viral or bacterial infection may encourage this invasion by creating an anaerobic micro environment [4]. Another explanation is based on the capacity of these bacteria to secrete hemolysins, hemagglutinins and leukocidins, resulting in the formation of micro-abscesses by fibrin and platelet aggregation.

The recent discovery of anti-infection defense mechanisms, in particular Toll like receptors, and the finding that these receptors have functional variations open up new avenues in the pathophysiology of the Lemierre's syndrome, as illustrated in this clinical case.

The innate immune response to *Fusobacterium necrophorum* is complex and involves both tissue immunity (cathelicidins and defensins) and cellular immunity (TLR receptors). Although *Fusobacterium necrophorum* is not a flagellate bacterium, it is capable of synthesizing Pilin [5]. Pilin and type IV pili (monomer), may be one of the TLR5 triggers. The TLR5-F616L and TLR5-R392 mutations, which are associated with infections by flagellate bacteria, such as *Legionella pneumophila* [6], may also be associated with *Fusobacterium necrophorum* infections. To date, there is no scientific proof with this assertion.

A second facet of the symptomatology of Lemierre's syndrome is the presence of hypercoagulability, resulting in thrombophilia. A procoagulating mutation of prothrombin was recently associated with this syndrome [7]. Interestingly, we observed a combination of one prothrombotic and one anti-fibrinolytic variations in our patient. The last one was the 4G-4G homozygous genotype of the PAI-1 gene which encodes for a primary anti-fibrinolytic molecule. This genotype is responsible for an increase in plasma concentrations of PAI-1. Moreover, this mutation alone [8] or in combination with other prothrombotic genetic anomalies [9,10] is a risk factor for myocardial infarction and venous thrombo-embolic phenomena. The pathophysiology of sepsis is due to imbalances in the coagulation and fibrinolysis systems, and any factor that accentuates these imbalances can influence the host response. Patients suffering from meningococemia and whose close relatives were carriers of the 4G-4G genotype were found to be 6 times more likely to develop septic shock rather than meningitis [11]. Moreover, this genotype was also found to be associated for an increase in the mortality of patients suffering from multiple inju-

ries [12] and meningococemia [13]. This SNP can therefore partly explain the physiopathology of Lemierre's syndrome, as well as the severity of the clinical picture in our patient. Similarly, the variation in tissue factor promoter results in a spontaneous and induced overexpression of this trigger of coagulation during sepsis. Of course we have assayed a selection of previously reported SNPs, but many other potentially important reported candidate SNPs have not been examined.

## Conclusion

To our knowledge, this article is the first to identify SNPs in a patient suffering from Lemierre's syndrome. The innate immune response and the prothrombogenic mutations observed in this patient could explain, at least in part, the symptoms of Lemierre's syndrome. Genomic study of several patients with Lemierre's syndrome may help to reveal its complex pathophysiology.

## Abbreviations

SNP: Single nucleotide polymorphism

TLR 5: Toll like 5 receptor gene

TF: Tissue Factor

PAI-1: Plasminogen-Activator-Inhibitor-1

PEEP: Positive end expiratory pressure

Fc-GR2: Fc receptor for IgG

MIF: macrophage migration inhibitory factor

EPCR: Endothelial protein C receptor

TNF: Tumor Necrosis Factor

SPD: Surfactant Protein D

## Competing interests

The author(s) declare that they have no competing interests.

## Authors' contributions

JMC, JPM and RG drafted the manuscript, and FG, OL, JPR, HL oversaw the sections on infectious disease. All authors read and approved the final manuscript.

## Acknowledgements

The authors acknowledge the technicians of the Cochin Institute for Genetics Analysis, and Dr Scott Butler for his help in manuscript editing. Written consent was obtained from the patient for publication of study.

## References

1. Lemierre A: **On certain septicaemias due to anaerobic organisms.** *Lancet* 1936, **1**:701-703.
2. Hagelskjaer LH, Prag J, Malczynski J, Kristensen JH: **Incidence and clinical epidemiology of necrobacillosis, including Lemierre's syndrome, in Denmark 1990-1995.** *Eur J Clin Microbiol Infect Dis* 1998, **17**(8):561-565.
3. Citron DM: **Update on the taxonomy and clinical aspects of the genus fusobacterium.** *Clin Infect Dis* 2002, **35**(Suppl 1):S22-7.
4. Tan ZL, Nagaraja TG, Chengappa MM: **Fusobacterium necrophorum infections: virulence factors, pathogenic mechanism and control measures.** *Vet Res Commun* 1996, **20**(2):113-140.
5. Desvaux M, Khan A, Beatson SA, Scott-Tucker A, Henderson IR: **Protein secretion systems in Fusobacterium nucleatum: genomic identification of Type 4 piliation and complete Type V pathways brings new insight into mechanisms of pathogenesis.** *Biochim Biophys Acta* 2005, **1713**(2):92-112.
6. Hawn TR, Verbon A, Lettinga KD, Zhao LP, Li SS, Laws RJ, Skerrett SJ, Beutler B, Schroeder L, Nachman A, Ozinsky A, Smith KD, Aderem A: **A common dominant TLR5 stop codon polymorphism abolishes flagellin signaling and is associated with susceptibility to legionnaires' disease.** *J Exp Med* 2003, **198**(10):1563-1572.
7. Schmid T, Miskin H, Schlesinger Y, Argaman Z, Kleid D: **Respiratory failure and hypercoagulability in a toddler With Lemierre's syndrome.** *Pediatrics* 2005, **115**(5):e620-2.
8. Balta G, Altay C, Gurgey A: **PAI-1 gene 4G/5G genotype: A risk factor for thrombosis in vessels of internal organs.** *Am J Hematol* 2002, **71**(2):89-93.
9. Texereau J, Pene F, Chiche JD, Rousseau C, Mira JP: **Importance of hemostatic gene polymorphisms for susceptibility to and outcome of severe sepsis.** *Crit Care Med* 2004, **32**(5 Suppl):S313-9.
10. Segui R, Estelles A, Mira Y, Espana F, Villa P, Falco C, Vaya A, Grancha S, Ferrando F, Aznar J: **PAI-1 promoter 4G/5G genotype as an additional risk factor for venous thrombosis in subjects with genetic thrombophilic defects.** *Br J Haematol* 2000, **111**(1):122-128.
11. Westendorp RG, Hottenga JJ, Slagboom PE: **Variation in plasminogen-activator-inhibitor-1 gene and risk of meningococcal septic shock.** *Lancet* 1999, **354**(9178):561-563.
12. Menges T, Hermans PW, Little SG, Langefeld T, Boning O, Engel J, Sluijter M, de Groot R, Hempelmann G: **Plasminogen-activator-inhibitor-1 4G/5G promoter polymorphism and prognosis of severely injured patients.** *Lancet* 2001, **357**(9262):1096-1097.
13. Haralambous E, Hibberd ML, Hermans PW, Ninis N, Nadel S, Levin M: **Role of functional plasminogen-activator-inhibitor-1 4G/5G promoter polymorphism in susceptibility, severity, and outcome of meningococcal disease in Caucasian children.** *Crit Care Med* 2003, **31**(12):2788-2793.
14. Ott I, Koch W, von Beckerath N, de Waha R, Malawaniec A, Mehilli J, Schomig A, Kastrati A: **Tissue factor promoter polymorphism -603 A/G is associated with myocardial infarction.** *Atherosclerosis* 2004, **177**(1):189-191.

## Pre-publication history

The pre-publication history for this paper can be accessed here:

<http://www.biomedcentral.com/1471-2334/6/115/prepub>