



Successful outcome of disseminated mucormycosis in a 3-year-old child suffering from acute leukaemia: the role of isavuconazole? A case report.

Marjorie Cornu, Benedicte Bruno, Severine Loridant, Pauline Navarin, Nadine Francois, Fanny Lanternier, Elisa Amzallag-Bellenger, Francois Dubos, Francoise Mazingue, Boualem Sendid

► To cite this version:

Marjorie Cornu, Benedicte Bruno, Severine Loridant, Pauline Navarin, Nadine Francois, et al.. Successful outcome of disseminated mucormycosis in a 3-year-old child suffering from acute leukaemia: the role of isavuconazole? A case report.. BMC Pharmacology and Toxicology, 2018, 19, pp.81. 10.1186/s40360-018-0273-7 . hal-02513581

HAL Id: hal-02513581

<https://hal.univ-lille.fr/hal-02513581>

Submitted on 20 Mar 2020

HAL is a multi-disciplinary open access archive for the deposit and dissemination of scientific research documents, whether they are published or not. The documents may come from teaching and research institutions in France or abroad, or from public or private research centers.

L'archive ouverte pluridisciplinaire **HAL**, est destinée au dépôt et à la diffusion de documents scientifiques de niveau recherche, publiés ou non, émanant des établissements d'enseignement et de recherche français ou étrangers, des laboratoires publics ou privés.



Distributed under a Creative Commons Attribution 4.0 International License

CASE REPORT

Open Access



Successful outcome of disseminated mucormycosis in a 3-year-old child suffering from acute leukaemia: the role of isavuconazole? A case report

Marjorie Cornu^{1†}, Bénédicte Bruno^{2†}, Séverine Loridan¹, Pauline Navarin², Nadine François¹, Fanny Lanternier^{3,4,5}, Elisa Amzallag-Bellenger⁶, François Dubos⁷, Françoise Mazingue² and Boualem Sendid^{1*}

Abstract

Background: The use of isavuconazole is approved for the management of invasive aspergillosis and mucormycosis, only in adults, as no paediatric pharmacology studies have been reported to date. Very few paediatric cases have been published concerning the use of isavuconazole. Amphotericin B is the only antifungal agent recommended in paediatric mucormycosis, but adverse effects and especially nephrotoxicity, even with the liposomal formulation, could be problematic. In this context, the use of other antifungal molecules active on Mucorales becomes needful.

Case presentation: We describe a case of mucormycosis with rapid onset dissemination in a 3-year-old girl recently diagnosed with acute lymphocytic leukaemia. She was successfully treated with isavuconazole alone and then in combination with liposomal amphotericin B. Isavuconazole therapy was guided by therapeutic drug monitoring.

Conclusions: This case offers new perspectives on the potential use of isavuconazole in children with mucormycosis, as an alternative or adjunct to liposomal amphotericin B.

Keywords: Isavuconazole, Mucormycosis, Paediatrics, Drug-monitoring, *Lichtheimia*

Background

The use of isavuconazole is approved for the management of invasive aspergillosis and mucormycosis, only in adults, as no paediatric pharmacology studies have been reported to date [1]. Very few paediatric cases have been published concerning the use of isavuconazole [2, 3]. Amphotericin B and posaconazole are the only antifungal molecules recommended in mucormycosis in patients with haematological malignancies [4]. However, posaconazole is not yet approved in paediatric population, and the availability of IV and new per os formulations is recent. Moreover adverse effects, especially nephrotoxicity, related to the use of amphotericin B, liposomal formulation included, could be problematic. In children, therapeutic options are

limited and the use of other antifungal molecules active on Mucorales becomes necessary.

Case presentation

At the end of 2015, a 3-year-old girl, with B-cell acute lymphocytic leukaemia with TEL-AML1 fusion and profound neutropenia, was started treatment with EORTC 58081 protocol (NCT01185886), medium risk AR1. After 19 days of prednisolone (60 mg/m²/day), two doses of vincristine (1.5 mg/m²), one dose of daunorubicin (30 mg/m²) and one dose of asparaginase (10,000 IU/m²), she developed febrile neutropenia with digestive problems. Procalcitonin and serum C-reactive protein (CRP) levels were 1.85 ng/mL and 91 mg/L, respectively. Chemotherapy was discontinued and antibiotherapy was started with ceftriaxone. Due to persistence of fever, ceftriaxone was switched on Day 3 to piperacillin-tazobactam for 14 days and amikacin for 3 days. At that time, neutrophil count was $0.5 \times 10^9/L$. Increasing CRP (350 mg/L) prompted the addition of

* Correspondence: bsendid@univ-lille2.fr

[†]Marjorie Cornu and Bénédicte Bruno contributed equally to this work.

¹Laboratoire de Parasitologie Mycologie, CHU Lille, Univ. Lille, INSERM U995 – LIRIC - Lille Inflammation Research International Centre, F-59000 Lille, France Full list of author information is available at the end of the article



caspofungin on Day 6 (70 mg/m² day 1, followed by 50 mg/m²/day) following a local protocol established according to international guidelines [5]. Twice weekly screening for serum mannan, galactomannan (Platelia™; Bio-Rad Laboratories) and (1,3)-β-D-glucan (Fungitell™; Associates of Cape Cod, Inc.) remained negative. On Day 10 of fever, a chest computed tomography (CT) scan showed condensation in the left lower lobe associated with right pleural effusion evocative of invasive aspergillosis. Treatment with intravenous voriconazole was started (9 mg/kg bid day 1, then 8 mg/kg bid) and caspofungin was stopped. An abdominal ultrasound showed bilateral nephromegaly. Direct microscopic examination, culture, galactomannan detection and *Aspergillus* q-PCR in bronchoalveolar lavage were negative. All blood cultures remained sterile.

On Day 21 of fever, neutrophil count was $11.2 \times 10^9/L$. Fundoscopy was performed because of a reduction in visual acuity, revealing multiple subretinal foci suspected to be fungal in origin. Direct microscopy of vitreous humour revealed large, aseptate, ribbon-like hyphae. Among the different mycological techniques used, only Mucorales q-PCR was positive for *Lichtheimia* spp. (Cq 31) in vitreous humour, but was negative in serum. Magnetic resonance imaging (MRI) showed two abscess-like cerebral lesions and confirmed the kidney infiltration (Fig. 1a). A diagnosis of disseminated mucormycosis was established.

Despite limited experience in children, voriconazole was switched to isavuconazole (ISAV) (compassionate off-label use) instead of liposomal amphotericin B (L-AmB), because of renal impairment. Each dose (70 mg every 8 h for 48 h, then 70 mg/day IV) was infused over 1 h. Plasma drug monitoring was implemented from Day 3 after ISAV introduction (AISAVI) and was repeated regularly up to Day 150 (Fig. 1a). Considering a target trough plasma level (TPL) of 2000–4000 ng/mL (approximate average adult TPL observed in Phase 3 studies) [6, 7], low TPL on Day 5 AISAVI prompted an increase in dose to 90 mg/day. A pharmacokinetic profile (Fig. 1b) obtained on Day 7 AISAVI showed that TPL decreased to 1110 ng/mL at 24 h. The ISAV dosage was changed to 90 mg twice daily and L-AmB (10 mg/kg/day) was added despite renal impairment because of the cerebral lesions and difficulties in achieving the ISAV TPL target. The TPL target was reached on Day 17 AISAVI and levels were stable by Day 24. In order to facilitate home nursing care, the route of administration was changed to capsules (100 mg bid). Due to difficulties in swallowing, the capsules were opened and the contents dissolved in an acidic beverage. After 1 week, the mixture was introduced via a nasogastric tube because of vomiting. Median TPL was 4890 ng/mL from Day 66 AISAVI and remained stable over time, while the maximum concentration was obtained between 1 or 2 h after administration, with values varying between 4200 and 4690 ng/mL (Fig. 1b).

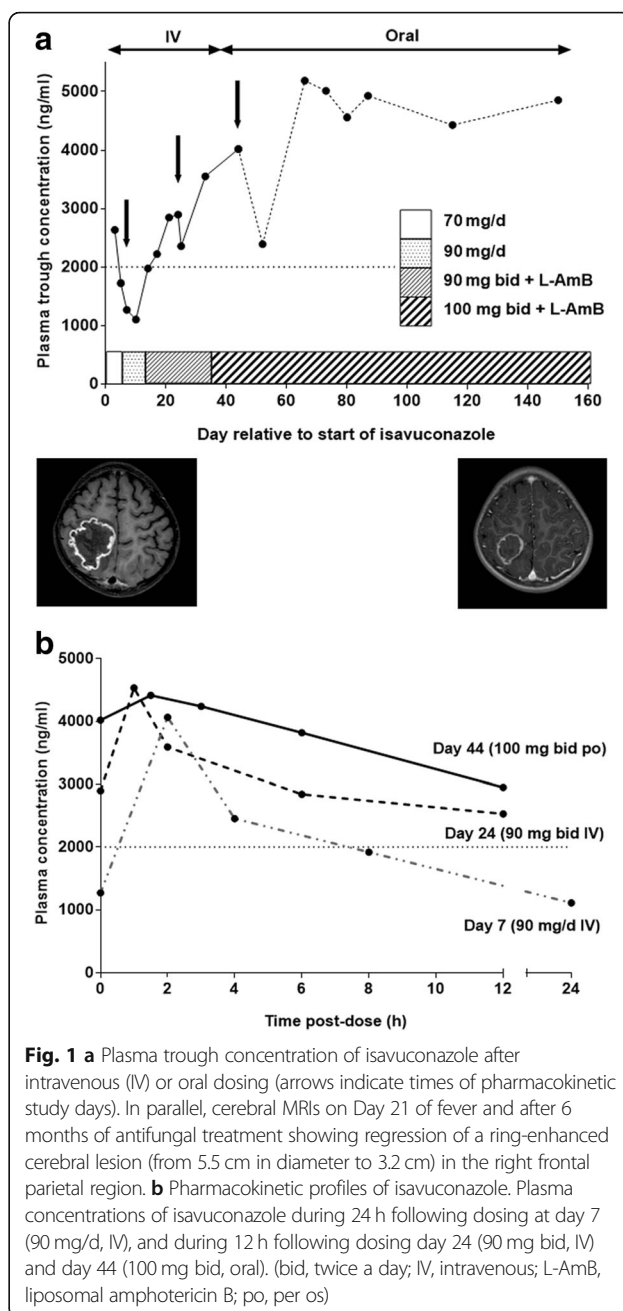

Fig. 1 **a** Plasma trough concentration of isavuconazole after intravenous (IV) or oral dosing (arrows indicate times of pharmacokinetic study days). In parallel, cerebral MRIs on Day 21 of fever and after 6 months of antifungal treatment showing regression of a ring-enhanced cerebral lesion (from 5.5 cm in diameter to 3.2 cm) in the right frontal parietal region. **b** Pharmacokinetic profiles of isavuconazole. Plasma concentrations of isavuconazole during 24 h following dosing at day 7 (90 mg/d, IV), and during 12 h following dosing day 24 (90 mg bid, IV) and day 44 (100 mg bid, oral). (bid, twice a day; IV, intravenous; L-AmB, liposomal amphotericin B; po, per os)

With the exception of slight nausea/vomiting during the first 2 months after initiation, no adverse effects were noted with ISAV, and liver enzymes were in the range of normal values observed in healthy subjects. The patient was in complete cytological and molecular remission and was chemotherapy-free for 7 months, until her leukaemia relapsed at 8 months. The patient was treated with the first-line CAALL-F01 protocol (NCT02716233), medium risk, and was in complete remission 4 months after relapse. Because of the risk of drug interactions, L-AmB (7 mg/kg/day) was continued alone for 4 months and was then replaced with ISAV (50 mg twice daily).

Antifungal treatment was maintained during maintenance chemotherapy. The size of the cerebral abscesses decreased between the first and last MRI (at 16 months) from 55×37 and 45×38.4 mm to 23.5×18 and 17×17 mm with persistence of hypometabolism on a fluorodeoxyglucose-positron emission tomography scan (FDG PET/CT). Renal insufficiency was stable with clearance of 78 ml/min/m^2 according to the Schwartz formula. The loss of left-sided vision was irreversible. After 24 months of treatment, the patient was still alive without further damage. The treatment timeline is shown in the Table 1.

Discussion and conclusions

The incidence of mucormycosis in Europe is increasing [8–10]. Haematological malignancy is the prominent underlying disease, accounting for 32–38% of cases [10]. Diagnosis of mucormycosis depends on a combination of clinical, radiological and mycological criteria, and is often missed or delayed. Our patient was diagnosed 25 days after the onset of fever. The time between the first symptoms and diagnosis ranges from 0 to 30 weeks [11]. In our patient, disseminated mucormycosis appeared as

an early complication of leukaemia (19 days after the start of chemotherapy). However, her fungal infection may have begun to develop before the diagnosis of leukaemia, probably in relation to the initial profound neutropenia. She rapidly presented with cerebral, ocular, pulmonary, muscular and renal lesions. Although surgery may improve survival [12, 13], the discovery of cerebral and disseminated lesions in this patient prevented surgical intervention. L-AmB is the most effective antifungal agent against Mucorales with doses up to 10 mg/kg [12, 14]. More recently, two azoles with potent activity against Mucorales have been developed as alternatives to L-AmB: posaconazole and ISAV [6, 12]. In animal models, azoles penetrate brain tissue well [15]. However, neither posaconazole nor ISAV drug are currently approved for paediatric use. Only an oral suspension posaconazole has been tested in children and this resulted in high inter- and intra-patient variability in serum concentrations [16]. An intravenous formulation was not available in France at that time. ECIL-6 guidelines recommend posaconazole with grade CIII as an alternative treatment if AmB formulations are contraindicated [4]. Recently, two trials

Table 1 Timeline of events

	Clinical features	Biology results	Antimicrobial therapy	
D-19	Start of chemotherapy	Neutropenia		
D0	Febrile neutropenia	High level of CRP and PCT	Antibiotherapy introduction	Ceftriaxone 100 mg/kg/d
D3	Persistence of fever	Rising of CRP and PCT rates	Antibiotherapy switch	Tazobactam Piperacillin 400 mg/kg/d Amikacine
D6	Persistence of fever		Adding antifungal therapy	Caspofungin 70 mg/m^2 day 1, then $50 \text{ mg/m}^2/\text{d}$
D10	Abnormal chest CT scan and abdominal ultra-sound		Antifungal combined therapy	Adding voriconazole 9 mg/kg bid day 1, then 8 mg/kg bid IV
D16		Negative BAL	Withdrawal Antibiotherapy and caspofungin	
D21		Positive Fundoscopy	Voriconazole intravitreal injection $50 \mu\text{g/ml}$	
D24	Abnormal brain MRI Initiation of TDM on D27		Switch antifungal therapy	Isavuconazole 70 mg every 8 h for 48 h, then 70 mg/d IV
D31				Isavuconazole 90 mg/d IV
D37			Antifungal combined therapy	Isavuconazole 90 mg bid IV L-AmB 10 mg/kg/d
D39	Fever resolution			
D58				Isavuconazole 100 mg bid <i>p.o</i>
D63	TPL steady state			
M6	Regression of lesions on imagery			
M8	Leukaemia relapse		Withdrawal isavuconazole	L-AmB 7 mg/kg/d
M12	Complete remission		Switch antifungal therapy	Isavuconazole 50 mg bid <i>p.o</i>
M16	Regression of lesions on imagery			

BAL bronchoalveolar lavage, bid, twice a day, CRP C-Reactive protein, d day, IV intra-venous, L-AmB liposomal amphotericin B, PCT procalcitonin, *p.o* per os, TDM therapeutic drug monitoring, TPL trough plasma level

(VITAL, SECURE) have been reported which led to the recent indication, in adults, of ISAV use in cases where L-AmB is inappropriate [17]. In view of the renal impairment in our patient, ISAV was considered as a treatment option [18].

According to a paediatric epidemiological study based on two large international registries of mucormycosis, mortality rates range from 41.3 to 66.6% in children suffering from malignancies [13]. Although dissemination was one of two significant factors influencing mortality, our patient is still alive 24 months after the diagnosis of mucormycosis. However, an assessment of the specific contribution of ISAV to this favourable outcome remains difficult. Indeed, the early termination of chemotherapy contributing to faster aplasia recovery, the prolonged remission of leukaemia without chemotherapy and the concomitant use of L-AmB at the start of antifungal therapy may all have played an important role in the outcome. However, it should be emphasized that the fungal lesions continued to regress under ISAV alone. Moreover, tolerance of ISAV was good and this case provides interesting information about ISAV pharmacokinetics and alternative routes of administration in the paediatric population.

Recently, the use of ISAV in three young children, between 4.5 and 7 years of age having developed mucormycosis, has been reported [2, 3]. For two of them, the initial dose of ISAV was lower than that in adult, 80 and 100 mg/day, respectively. The remaining one received the adult dosage (200 mg/day). In the present case, we started with the recommended dose of 70 mg/day after a loading dose. Because of the absence of data in children, initial estimation of dose was obtained via extrapolation approach based on pharmacokinetic-pharmacodynamic modelling and calculation based on body surface area. Altogether, pharmacokinetics studies obtained from these patients suggest that a lower dosage of ISAV is not appropriate for the management of paediatric patients. Indeed, higher drug clearance rate and shorter half-life of ISAV in children as compared with adults may explain lower trough levels obtained in these three cases [2]. The final dosage for two paediatric cases was 200 mg/day, the 7-year-old girl received a higher dose increased to 2×200 mg/day. In the three previous cases, while the infection was progressing despite surgery/debridement and lipid formulations of AmB, the clinical states improved with the addition of ISAV as salvage therapy. No side effects were reported in all of these paediatric cases, which underline the safety of isavuconazole in this population.

Although more evidence is needed to support its paediatric use, this case offers new perspectives on the use of ISAV. Due to the current lack of an established paediatric dose, therapeutic drug monitoring of ISAV must be performed to guide therapy.

Abbreviations

AISAV: After isavuconazole introduction; CRP: C-reactive protein; FDG PET/CT: Fluorodeoxyglucose-positron emission tomography scan; ISAV: Isavuconazole; L-AmB: Liposomal amphotericin B; MRI: Magnetic resonance imaging; TPL: Trough plasma level

Acknowledgements

Not applicable.

Funding

This work was supported by internal funding "Fonds d'aide à l'émergence et à l'excellence du CHRU de Lille-Bonus H".

Availability of data and materials

Not applicable

Authors' contributions

MC, BB, SL, PN, NF, FL, EAB, FB, FM and BS were involved in the patient care and the management of her fungal disease. MC, BB, SL, FD and BS wrote the manuscript. All authors read and approved the final version of the manuscript.

Ethics approval and consent to participate

Basilea Pharmaceutica International Ltd., provided the medication for compassionate use in the context of a Temporary Authorization for Use which was granted by the French National Agency for Medicines and Health Products Safety. Its authorization has been obtained after a multidisciplinary consultation meeting.

In this context, the parents of the child were informed and gave their consent for compassionate use of isavuconazole.

Consent for publication

Written informed consent for publication of their clinical details and/or clinical images was obtained from the parent of the patient. A copy of the consent form is available for review by the Editor of this journal.

Competing interests

The authors declare that they have no competing interests.

Publisher's Note

Springer Nature remains neutral with regard to jurisdictional claims in published maps and institutional affiliations.

Author details

¹Laboratoire de Parasitologie Mycologie, CHU Lille, Univ. Lille, INSERM U995 – LIRIC - Lille Inflammation Research International Centre, F-59000 Lille, France.

²Service d'Onco-Hématologie Pédiatrique, CHU Lille, F-59000 Lille, France.

³Paris Descartes University, Sorbonne Paris Cité, Infectious Diseases Unit, Necker-Enfants Malades University Hospital, AP-HP, Imagine Institute, Paris, France.

⁴Institut Pasteur, Unité de Mycologie Moléculaire, CNRS URA3012, Paris, France.

⁵Institut Pasteur, Centre National de Référence Mycoses Invasives et Antifongiques, Paris, France.

⁶Service de Radio-pédiatrie, CHU Lille, F-59000 Lille, France.

⁷Service des urgences et maladies infectieuses pédiatriques, CHU Lille et Univ. Lille, F-59000 Lille, France.

Received: 4 September 2018 Accepted: 21 November 2018

Published online: 06 December 2018

References

- Ullmann AJ, Aguado JM, Arikan-Akdagli S, Denning DW, Groll AH, Lagrou K, Lass-Flörl C, Lewis RE, Muñoz P, Verweij PE et al. Diagnosis and management of Aspergillus diseases: executive summary of the 2017 ESCMID-ECMM-ERS guideline. *Clin Microbiol Infect.* 2018. <https://doi.org/10.1016/j.cmi.2018.01.002>.
- Barg AA, Malkiel S, Bartuv M, Greenberg G, Toren A, Keller N. Successful treatment of invasive mucormycosis with isavuconazole in pediatric patients. *Pediatr Blood Cancer.* 2018. <https://doi.org/10.1002/pbc.27281>.
- Pomorska A, Malecka A, Jaworski R, Radon-Proskura J, Hare RK, Nielsen HV, Andersen LO, Jensen HE, Arendrup MC, Irga-Jaworska N. Isavuconazole in a successful combination treatment of disseminated mucormycosis in a child with acute lymphoblastic leukaemia and generalized haemochromatosis: a

- case report and review of the literature. *Mycopathologia*. 2018. <https://doi.org/10.1007/s11046-018-0287-0>.
4. Tissot F, Agrawal S, Pagano L, Petrikos G, Groll AH, Skiada A, Lass-Flörl C, Calandra T, Viscoli C, Herbrecht R. ECIL-6 guidelines for the treatment of invasive candidiasis, aspergillosis and mucormycosis in leukemia and hematopoietic stem cell transplant patients. *Haematologica*. 2017. <https://doi.org/10.3324/haematol.2016.152900>.
 5. Groll AH, Castagnola E, Cesaro S, Dalle JH, Engelhard D, Hope W, Roilides E, Styczynski J, Warris A, Lehnbecher T et al. Fourth European conference on infections in Leukaemia (ECIL-4): guidelines for diagnosis, prevention, and treatment of invasive fungal diseases in paediatric patients with cancer or allogeneic haemopoietic stem-cell transplantation. *Lancet Oncol*. 2014. [https://doi.org/10.1016/S1470-2045\(14\)70017-8](https://doi.org/10.1016/S1470-2045(14)70017-8).
 6. Marty FM, Ostrosky-Zeichner L, Cornely OA, Mullane KM, Perfect JR, Thompson GR, 3rd, Alangaden GJ, Brown JM, Fredricks DN, Heinz WJ et al. Isavuconazole treatment for mucormycosis: a single-arm open-label trial and case-control analysis. *Lancet Infect Dis*. 2016. [https://doi.org/10.1016/S1473-3099\(16\)00071-2](https://doi.org/10.1016/S1473-3099(16)00071-2).
 7. Maertens JA, Raad, II, Marr KA, Patterson TF, Kontoyannis DP, Cornely OA, Bow EJ, Rahav G, Neofytos D, Aoun M et al. Isavuconazole versus voriconazole for primary treatment of invasive mould disease caused by *Aspergillus* and other filamentous fungi (SECURE): a phase 3, randomised-controlled, non-inferiority trial. *Lancet*. 2016. [https://doi.org/10.1016/S0140-6736\(15\)01159-9](https://doi.org/10.1016/S0140-6736(15)01159-9).
 8. Bitar D, Van Cauteren D, Lanternier F, Dannaoui E, Che D, Dromer F, Desenclos JC, Lortholary O. Increasing incidence of zygomycosis (mucormycosis), France, 1997–2006. *Emerg Infect Dis*. 2009. <https://doi.org/10.3201/eid1509.090334>.
 9. Skiada A, Pagano L, Groll A, Zimmerli S, Dupont B, Lagrou K, Lass-Flörl C, Bouza E, Klimko N, Gaustad P et al. Zygomycosis in Europe: analysis of 230 cases accrued by the registry of the European Confederation of Medical Mycology (ECMM) working group on Zygomycosis between 2005 and 2007. *Clin Microbiol Infect*. 2011. <https://doi.org/10.1111/j.1469-0691.2010.03456.x>.
 10. Petrikos G, Skiada A, Drogari-Apiranthitou M. Epidemiology of mucormycosis in Europe. *Clin Microbiol Infect*. 2014. <https://doi.org/10.1111/1469-0691.12563>.
 11. Lanternier F, Dannaoui E, Morizot G, Elie C, Garcia-Hermoso D, Huerre M, Bitar D, Dromer F, Lortholary O, French Mycosis Study G. A global analysis of mucormycosis in France: the RetroZygo study (2005–2007). *Clin Infect Dis*. 2012. <https://doi.org/10.1093/cid/cir880>.
 12. Cornely OA, Alikan-Akdagli S, Dannaoui E, Groll AH, Lagrou K, Chakrabarti A, Lanternier F, Pagano L, Skiada A, Akova M et al. ESCMID and ECMM joint clinical guidelines for the diagnosis and management of mucormycosis 2013. *Clin Microbiol Infect*. 2014. <https://doi.org/10.1111/1469-0691.12371>.
 13. Pana ZD, Seidel D, Skiada A, Groll AH, Petrikos G, Cornely OA, Roilides E, Collaborators of Zygomycosis.net and/or FungiScope R. Invasive mucormycosis in children: an epidemiologic study in European and non-European countries based on two registries. *BMC Infect Dis*. 2016. <https://doi.org/10.1186/s12879-016-2005-1>.
 14. Lanternier F, Poiree S, Elie C, Garcia-Hermoso D, Bakouboula P, Sitbon K, Herbrecht R, Wolff M, Ribaud P, Lortholary O et al. Prospective pilot study of high-dose (10 mg/kg/day) liposomal amphotericin B (L-AMB) for the initial treatment of mucormycosis. *J Antimicrob Chemother*. 2015. <https://doi.org/10.1093/jac/dkv236>.
 15. Felton T, Troke PF, Hope WW. Tissue penetration of antifungal agents. *Clin Microbiol Rev*. 2014. <https://doi.org/10.1128/CMR.00046-13>.
 16. Jancel T, Shaw PA, Hallahan CW, Kim T, Freeman AF, Holland SM, Penzak SR. Therapeutic drug monitoring of posaconazole oral suspension in paediatric patients younger than 13 years of age: a retrospective analysis and literature review. *J Clin Pharm Ther*. 2016. <https://doi.org/10.1111/jcpt.12483>.
 17. Ledoux MP, Toussaint E, Denis J, Herbrecht R. New pharmacological opportunities for the treatment of invasive mould diseases. *J Antimicrob Chemother*. 2017. <https://doi.org/10.1093/jac/dkx033>.
 18. Farmakiotis D, Kontoyannis DP. Mucormycoses. *Infect Dis Clin N Am*. 2016. <https://doi.org/10.1016/j.idc.2015.10.011>.

Ready to submit your research? Choose BMC and benefit from:

- fast, convenient online submission
- thorough peer review by experienced researchers in your field
- rapid publication on acceptance
- support for research data, including large and complex data types
- gold Open Access which fosters wider collaboration and increased citations
- maximum visibility for your research: over 100M website views per year

At BMC, research is always in progress.

Learn more biomedcentral.com/submissions

