

**Assessment of myocardial and LV blood pool
post-contrast T1 evolution: comparison between healthy
subjects and patients with hypertrophic cardiomyopathy**

Nadjia Kachenoura, Laila Besson-Hajji, Martin Graves, Scott Reid, Golmehr
Ashrafpoor, Laurent Macron, Arshid Azarine, Alban Redheuil, Elie
Mousseaux

► **To cite this version:**

Nadjia Kachenoura, Laila Besson-Hajji, Martin Graves, Scott Reid, Golmehr Ashrafpoor, et al.. Assessment of myocardial and LV blood pool post-contrast T1 evolution: comparison between healthy subjects and patients with hypertrophic cardiomyopathy. *Journal of Cardiovascular Magnetic Resonance*, BioMed Central, 2013, 15 (Suppl 1), pp.E44. <inserm-00782660>

HAL Id: inserm-00782660

<http://www.hal.inserm.fr/inserm-00782660>

Submitted on 30 Jan 2013

HAL is a multi-disciplinary open access archive for the deposit and dissemination of scientific research documents, whether they are published or not. The documents may come from teaching and research institutions in France or abroad, or from public or private research centers.

L'archive ouverte pluridisciplinaire **HAL**, est destinée au dépôt et à la diffusion de documents scientifiques de niveau recherche, publiés ou non, émanant des établissements d'enseignement et de recherche français ou étrangers, des laboratoires publics ou privés.

POSTER PRESENTATION

Open Access

Assessment of myocardial and LV blood pool post-contrast T1 evolution: comparison between healthy subjects and patients with hypertrophic cardiomyopathy

Nadjia Kachenoura^{1*}, Laila Besson-Hajji^{1,2}, Martin J Graves³, Scott Reid⁴, Golmehr Ashrafpoor², Laurent Macron², Arshid Azarine², Alban Redheuil^{1,2}, Elie Mousseaux^{1,2}

From 16th Annual SCMR Scientific Sessions
San Francisco, CA, USA. 31 January - 3 February 2013

Background

The choice of post contrast acquisition time is crucial to optimize T1 mapping. Indeed, equilibrium is required for a reliable characterization of interstitial myocardial fibrosis. The majority of studies regarding T1 equilibrium were performed on healthy subjects. Accordingly, the aims of our study were 1) to assess post-contrast T1 Kinetics in HCM patients, in comparison to healthy volunteers, and 2) to determine acquisition times that enable a better differentiation between the two groups.

Methods

We studied 14 HCM patients (10 males, age:58±12 years, myocardial wall thickness=12±4 mm, Heart rate=61±9 bpm), diagnosed by echocardiography, and 9 healthy volunteers (4 males, age:33±16 years, myocardial wall thickness=5±1 mm, Heart rate=71±10 bpm). Patients with arrhythmia or renal failure were excluded. Modified Look-Locker Inversion Recovery (MOLLI) sequences were acquired on a mid-ventricular short axis slice before contrast and every 5 minutes after a bolus injection (0.2 mmol/Kg, Dotarem) over 20 minutes. Segmental T1 values were calculated after myocardial delineation on each T1 map. Furthermore, presence of LGE was assessed visually in 20 segments from 2D LGE images.

Results

Pre-contrast myocardial T1 values were significantly ($p<0.0001$) higher in the HCM group (Figure 1). Myocardial T1 values decreased drastically in HCM patients at 5 minutes, and were significantly lower than myocardial T1 values in controls ($p<0.0001$). In controls, myocardial T1 reached steady state between 10 and 15 minutes while T1 values increased progressively and significantly in HCM. Of note, at 15 minutes, which is the acquisition time used in several studies, no significant differences in myocardial T1 were found between the HCM and control groups. At 20 minutes, myocardial T1 was significantly higher in controls reflecting a normal myocardial contrast wash-out ($p=0.003$). Similar results were found after excluding segments with LGE in HCM patients. Similar trends in the LV cavity T1 changes were observed between the 2 groups.

Conclusions

While differences in myocardial T1 values were found to be highly significant between HCM and controls pre contrast and at 5 and 20 minutes after injection, no significant differences were found at 15 minutes. Accordingly, tailored acquisition times may be necessary for the characterization of myocardial interstitial fibrosis in differing conditions.

¹INSERM U678, Paris, France

Full list of author information is available at the end of the article



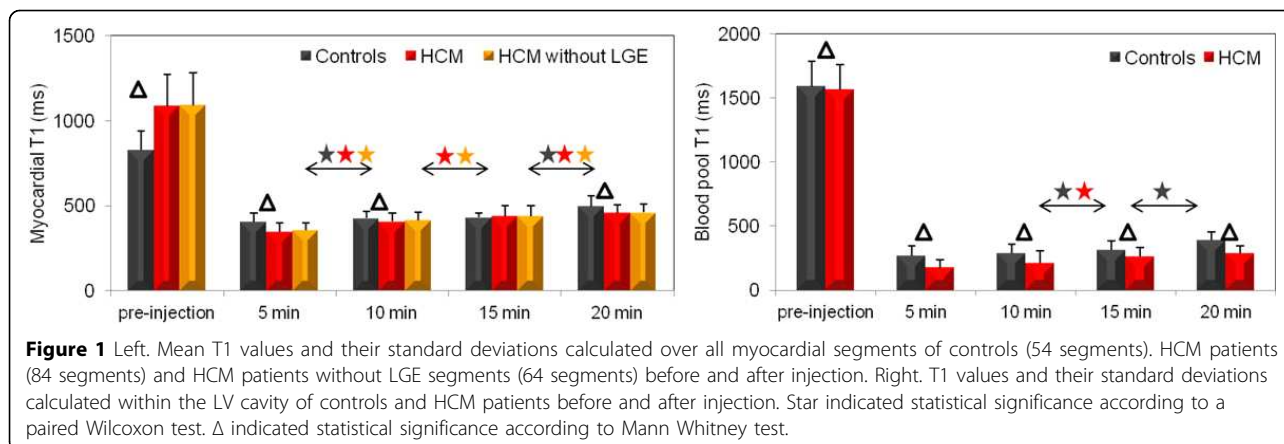

Funding

None.

Author details

¹INSERM U678, Paris, France. ²Cardiovascular Radiology department, European Hospital Georges Pompidou, Paris, France. ³Cambridge University Hospitals NHS Foundation Trust, Cambridge, UK. ⁴GE Healthcare, Cambridge, UK.

Published: 30 January 2013

doi:10.1186/1532-429X-15-S1-E44

Cite this article as: Kachenoura *et al.*: Assessment of myocardial and LV blood pool post-contrast T1 evolution: comparison between healthy subjects and patients with hypertrophic cardiomyopathy. *Journal of Cardiovascular Magnetic Resonance* 2013 **15**(Suppl 1):E44.

Submit your next manuscript to BioMed Central and take full advantage of:

- Convenient online submission
- Thorough peer review
- No space constraints or color figure charges
- Immediate publication on acceptance
- Inclusion in PubMed, CAS, Scopus and Google Scholar
- Research which is freely available for redistribution

Submit your manuscript at
www.biomedcentral.com/submit

 BioMed Central